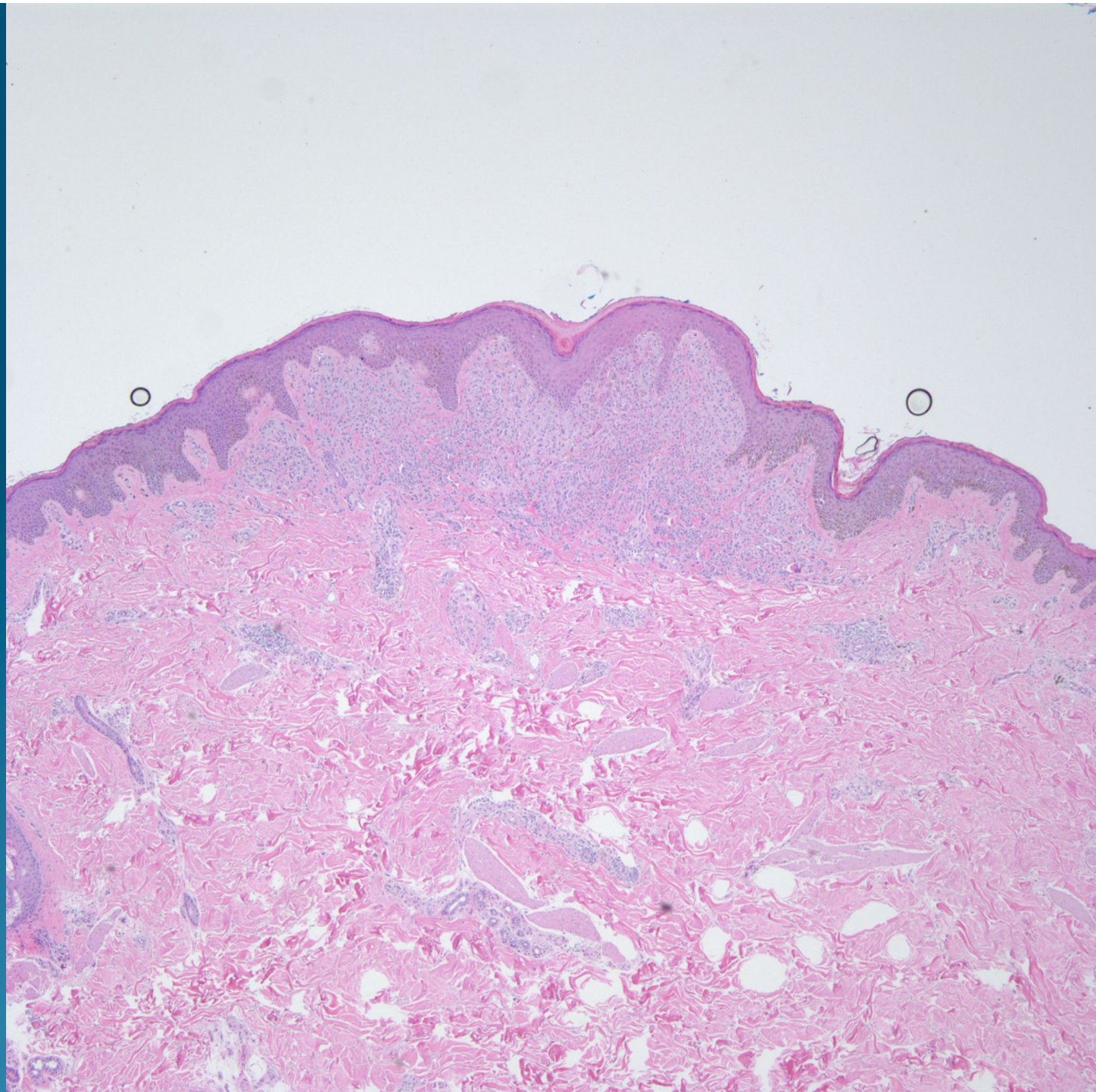
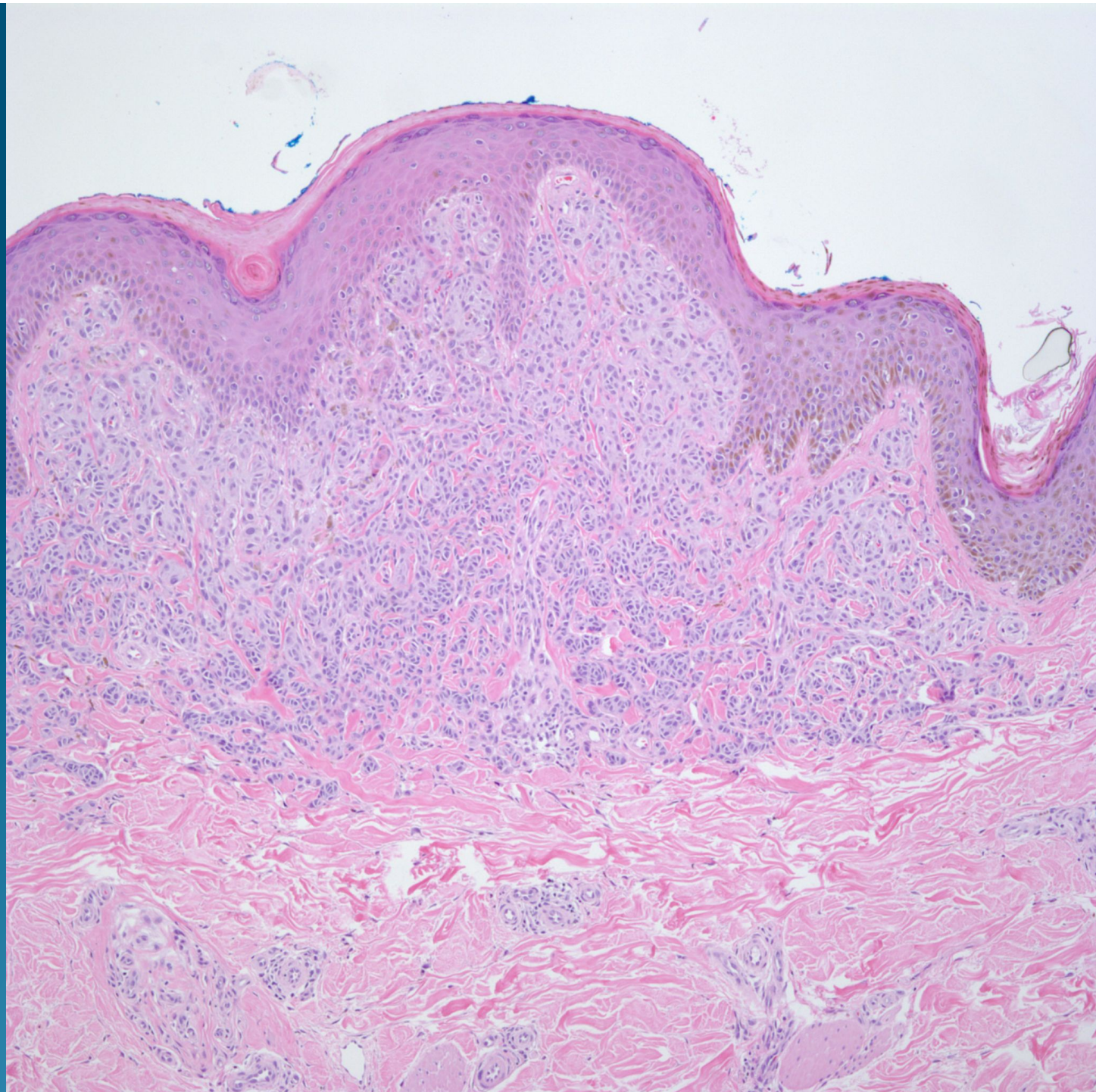
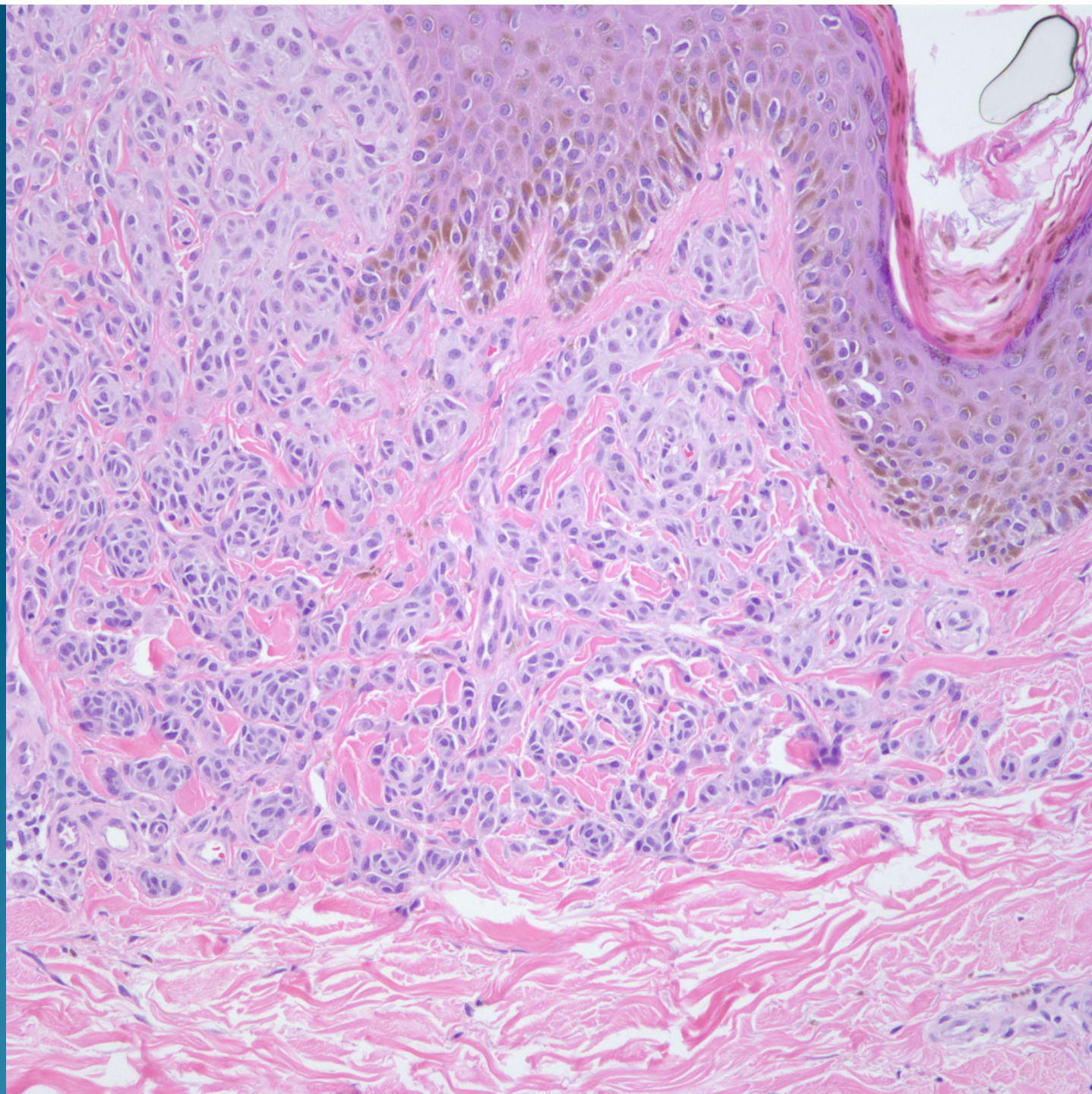
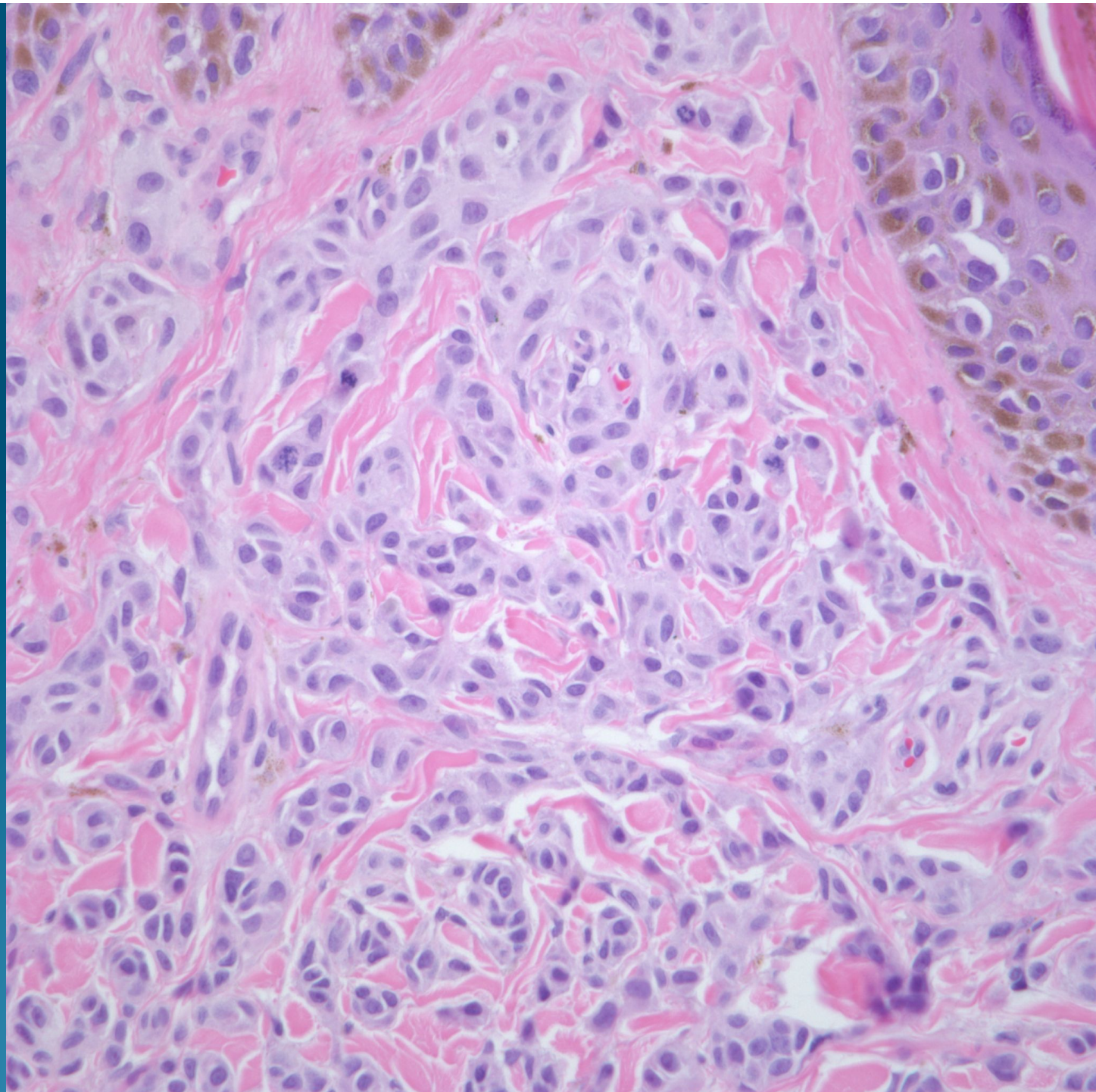
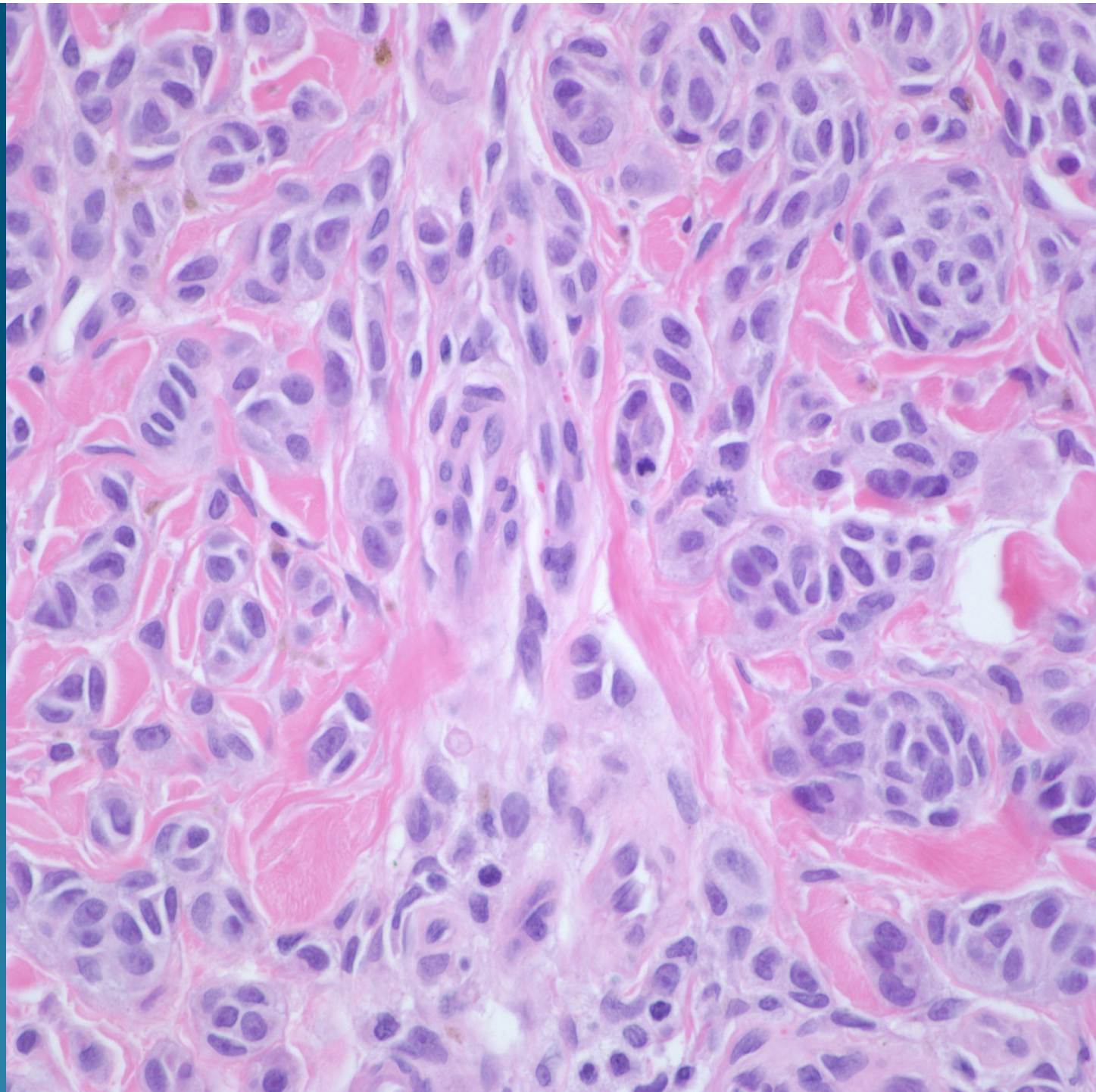












Nevoid Malignant Melanoma

Silhouette of benign melanocytic nevus

No
maturation
Of
melanocytes

Mitotic
Figures
In deep
Dermal
Melano-
cytes

Cytologically atypical melanocytes with
Prominent nucleoli in deep dermis

